

Journal section: *Oral Medicine and Pathology*
 Publication Types: *Case Report*

doi:10.4317/jced.53893
<http://dx.doi.org/10.4317/jced.53893>

Gingival varices treated with monoethanolamine oleate: A rare case report

Sarah Campos-de Sales ¹, Camila-Nazaré-Alves-de Oliveira Kato ², Mariana-Saturnino de Noronha ³, Wagner-Henriques Castro ⁴, Ricardo-Alves Mesquita ⁴

¹ DDS, Department of Oral Surgery and Pathology, School of Dentistry, Universidade Federal of Minas Gerais, Belo Horizonte, Brasil

² DDS, Msc student, Department of Oral Surgery and Pathology, School of Dentistry, Universidade Federal of Minas Gerais, Belo Horizonte, Brasil

³ DDS, Msc student, Department of Oral Surgery and Pathology, School of Dentistry, Universidade Federal of Minas Gerais, Belo Horizonte, Brasil

⁴ Professor, Msc, PhD, Department of Oral Surgery and Pathology, School of Dentistry, Universidade Federal of Minas Gerais, Belo Horizonte, Brasil

Correspondence:

Universidade Federal de Minas Gerais
 Faculdade de Odontologia, sala 3202 D
 Av. Antônio Carlos 6627, Pampulha - 31270-901
 Belo Horizonte, Minas Gerais - Brasil
cnao20@yahoo.com.br

Campos-de Sales S, Kato CNAO, de Noronha MS, Castro WH, Mesquita RA. Gingival varices treated with monoethanolamine oleate: A rare case report. J Clin Exp Dent. 2018;10(2):e192-5.
<http://www.medicinaoral.com/odo/volumenes/v10i2/jcedv10i2p192.pdf>

Received: 31/03/2017
 Accepted: 06/12/2017

<p>Article Number: 53893 © Medicina Oral S. L. C.I.F. B 96689336 - eISSN: 1989-5488 eMail: jced@jced.es Indexed in: Pubmed Pubmed Central® (PMC) Scopus DOI® System</p>	<p>http://www.medicinaoral.com/odo/indice.htm</p>
---	--

Abstract

Varices are benign blood vessel lesions that are common in the head and neck regions. The aim of this case report is to highlight an uncommon case of gingival varices and its diagnosis and management. This is the second time that a case of varices has been reported at this site. Monoethanolamine oleate (MO) at a 2.5% concentration was used as the treatment. A 66-year-old woman presented spontaneous gingival bleeding in the region of the mandibular first and second left molars. A macula and gingival enlargement on the interproximal papillae were observed. No bleeding was observed during the oral examination. The clinical diagnosis was varices. The patient was given two sessions of sclerotherapy with 2.5% MO applied to the lesion, with 15 days between applications. The lesion showed total clinical resolution, and the patient is in follow-up. This paper reports a rare case of varices in the gingival mandible, with the diagnosis based on the patient's age, time evolution of the lesion's, and its clinical characteristics. The concentration of 2.5% MO is safe and efficient, a conservative treatment, and easy to apply.

Key words: *Vascular anomalies, vascular diseases, gingiva, varices, sclerotherapy, monoethanolamine oleate.*

Introduction

Vascular anomalies (VAs) are benign lesions that affect blood vessels. For the most part, these anomalies affect the head and neck, the oral cavity, and the upper aerodigestive tract (1). Mulliken and Glowacki (2) classified VA into hemangiomas and vascular malformations. As many types of VAs have been described, some are simi-

lar, and the terminology is frequently imprecise. In the current classification, two groups of lesions are known: tumors and malformations (3). The malformations are subdivided into low-flow (venous, lymphatic, and capillary) and high-flow (3,4). Varices represent acquired anomalies of extremely dilated local dermal or submucosal veins.

Studies of oral lesion prevalence have indicated that 7-9% are varices (5,6). A descriptive analysis of the prevalence of 154 VAs showed oral varices as the most frequent vascular lesion (65.6%) (7). Clinically, varices occur as red to purple papulae, nodules, or ridges commonly found on the tongue, lip, or cheeks, but they are rare in the gingiva (8,9). Diagnosis depends on the clinical manifestations, the age of the patient, etiologic factors, and the anatomical distribution of the disease (9). Cryosurgery and sclerotherapy have been used in the treatment of oral varices (7,8,10,11).

Considering the rare occurrence of and the difficulty of managing varices in the gingiva, the aim of this case report is to describe gingival varices treated with sclerotherapy. This kind of lesion was reported before (12) but is still very rare; this is only the second report.

Case report

A 66-year-old white woman was referred to the Oral Medicine Service, School of Dentistry, Universidade Federal Minas Gerais, Brazil, for evaluation of spontaneous bleeding between the mandibular first and second left molars. Her medical history revealed controlled systemic arterial hypertension.

The patient reported that the bleeding had been present for 3 years. She also had several episodes of difficulty containing the bleeding, which she described as “filling the mouth”. A clinical extraoral exam showed multiple punctate erythematous papulae on the upper and lower lips (Fig. 1A). A periapical radiograph showed evidence of endodontic treatment on the mandibular second left premolar and first and second left molars, but no changes were associated with the alveolar bone (Fig. 1B). An intraoral examination found, near the mandibular left first and second molars, an erythematous and irregular macula in the gingival region that was approximately 10 mm from the lingual area and 3 mm from the cervical vestibular area, as well as tissue enlargement on the interproximal papillae. We observed a swelling in the lingual area, which was not involved in the lesion (Fig. 1C,D). No bleeding was observed during oral examination. The international normalized ratio (INR) for prothrombin times and the complete blood count (CBC) showed regular values.

A diagnosis of varices was made for the red macula. The patient was informed, and a written informed consent was obtained prior to the treatment. The proposed treatment was sclerotherapy with 0.1 ml of 2.5% monoethanolamine oleate (MO), given through intraluminal injection in the mandibular gingival lingual region, near the first and second left molars (Fig. 2). The patient was treated with two sessions of sclerotherapy, with a 15-day interval between applications (11). The varices regressed after two therapy sessions, and according to the patient, the spontaneous bleeding has stopped (Fig. 3). Lingual swelling remains with no alterations; it was diagnosed as hypertrophic gingiva. No recurrence was observed after 18 months.

The patient was treated with two sessions of sclerotherapy, with a 15-day interval between applications (11). The varices regressed after two therapy sessions, and according to the patient, the spontaneous bleeding has stopped (Fig. 3). Lingual swelling remains with no alterations; it was diagnosed as hypertrophic gingiva. No recurrence was observed after 18 months.

The varices regressed after two therapy sessions, and according to the patient, the spontaneous bleeding has stopped (Fig. 3). Lingual swelling remains with no alterations; it was diagnosed as hypertrophic gingiva. No recurrence was observed after 18 months.

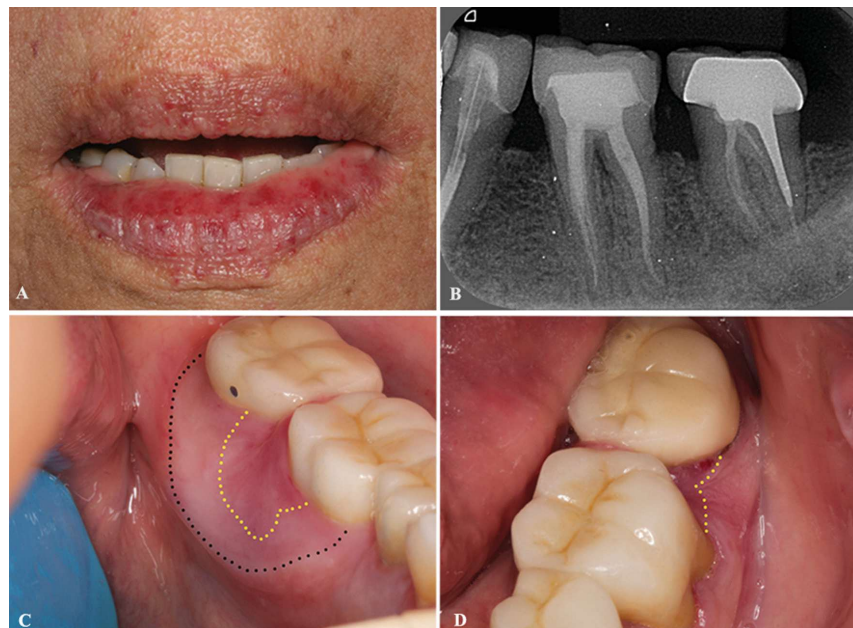

Fig. 1: A) Extraoral view of the patient, multiple punctate erythematous macules on the upper and lower lips are noted. B) Periapical radiograph demonstrated endodontic treatments in the mandibular second left premolar, first and second left molars, but no changes associated with the alveolar bone. C,D) Clinical presentation of the lesion, red macula on lingual and vestibule gingiva (yellow dotted), and gingival swelling on lingual (black dotted). C) Lingual view; B) Vestibular view.



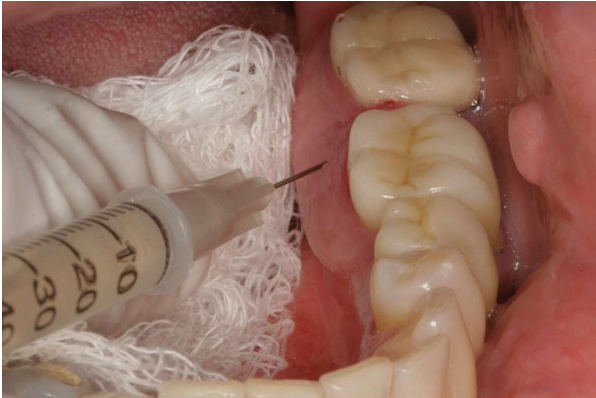

Fig. 2: Treatment with 0.1 mL of the 2.5% monoethanolamine oleate of gingival.

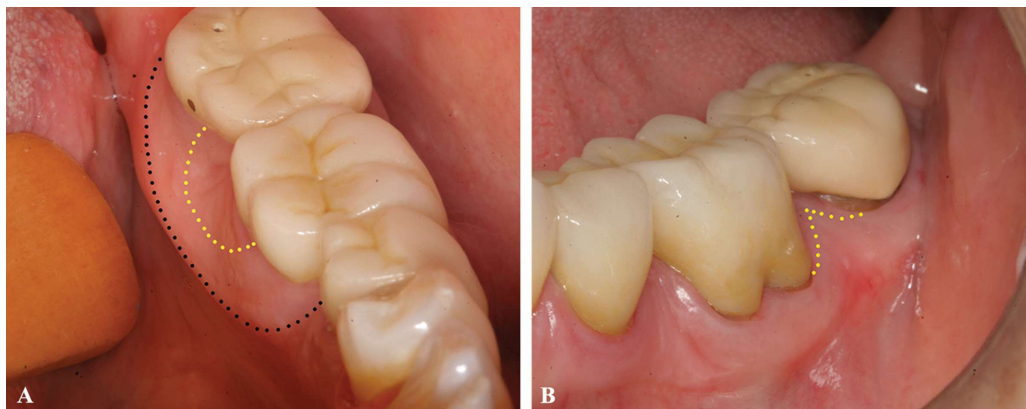

Fig. 3: Following-up of 6 months. Total clinical resolution of the lesion (yellow dotted) and remains swelling in the lingual area (black dotted) A: Lingual view B: Vestibular view.

Discussion

The incidence of sublingual varices has been shown to increase with age (8). The pathogenesis of the varices is associated with age-related degeneration, which occurs loss of the conjunctive tissue tonus that supports vessel tonus (13). The possible connection between cardiovascular diseases and varices has been discussed, and it appears that sublingual varices are significantly associated with age, smoking, and cardiovascular diseases, although the authors could not explain the relationship (8,14). Although varices are frequent vascular diseases, they are not included in the classification of VAs (3,4). The ventral surface of the tongue is a common site of oral varices. The floor of the mouth, the lips, and the buccal mucosa are less common sites (6). This study reports a rare case of gingival varices in the mandible. In 1973, another case of oral varices was described, which the patient was 63-year-old, like the current case, and had a large, red, asymptomatic nodule of 5-6 years' evolution on the mandibular gingiva. The treatment was surgical excision. Through a histopathological examination, a diagnosis of varices was given (12). Hemangioma, vascular malformation, and oral pyoge-

nic granuloma are differential diagnoses of oral varices. Hemangioma is a proliferation of endothelial cells common in infancy, which displays a rapid growth phase followed by a gradual involution. Vascular malformations are structural abnormalities of the blood vessels without endothelial proliferation. These conditions are present at birth and persist throughout life, while the pyogenic granuloma is an exaggerated soft tissue response and vascular proliferation resulting from chronic low-grade irritation. It is most common in children and young adults (15). In contrast, varices are benign, acquired vascular lesions and common in older people (7,8).

In most cases of oral varices, the history of the disease and the clinical examination are sufficient to establish

the diagnosis (10). In the current study, the diagnosis was based on the patient's age, time evolution of lesion, and lack of spontaneous involution of the lesion, as well as the observation of erythematous areas on the lips. Varices are generally asymptomatic and require not treatment (7). In this case, the patient presented several episodes of difficulty containing the bleeding that affected her quality of life. Therefore, treatment was necessary. Sclerotherapy with MO is a treatment for VA located in various parts of the body. Treatment with MO is painless and causes no fibrosis, no burning, tissue loss, or bleeding; it is also low-cost, easy to apply, and a conservative treatment (11). These features make MO a good choice for management of gingival diseases.

This paper reports a rare case of varices in the gingival mandible, with a diagnosis based on the patient's age, time of lesion evolution, and clinical characteristics. Treatment with 2.5% MO was a safe and efficient choice.

References

1. Buckmiller LM, Richter GT, Suen JY. Diagnosis and management of hemangiomas and vascular malformations of the head and neck. *Oral Diseases*. 2010;16:405-18.
2. Mulliken JB, Glowacki J. Hemangiomas and vascular malforma-

- tions in infants and children: a classification based on endothelial characteristics. *Plastic Reconstr Surg.* 1982;69:412-22.
3. Fowell C, Vereá Linares C, Jones R, Nishikawa H, Monaghan A. Venous malformations of the head and neck: current concepts in management. *Br J Oral Maxillofac Surg.* 2017;55:3-9.
 4. Ernemann U, Kramer U, Miller S, Bisdas S, Rebmann H, Breuninger H, et al. Current concepts in the classification, diagnosis and treatment of vascular anomalies. *Europ J of Radiol.* 2010;75:2-11.
 5. Espinoza I, Rojas R, Aranda W, Gamonal J. Prevalence of oral mucosal lesions in elderly people in Santiago, Chile. *J Oral Patho Med.* 2003;32:571-5.
 6. Raposo A, Monsalves MJ, Aravena P, Sanhueza A. Prevalence of Oral Mucosal Lesions at the Hernán Henríquez Aravena Hospital of Temuco. *Int J Morphol.* 2011;29:622-7.
 7. Corrêa PH, Nunes LCC, Johann ACBR, Aguiar MCF, Gomez RS, Mesquita RA. Prevalence of oral hemangioma, vascular malformation and varix in a Brazilian population. *Braz Oral Res.* 2007;21:40-5.
 8. Ettinger RL, Manderson RD. A clinical study of sublingual varices. *Oral Surg Oral Med Oral Pathol.* 1974;38:540-45.
 9. Eklöf B, Rutherford RB, Bergan JJ, Carpentier PH, Gloviczki P, Kistner RL, et al. Revision of the CEAP classification for chronic venous disorders: Consensus statement. *J Vasc Surg.* 2004;40:1248-52.
 10. Gomes CC, Gomez RS, do Carmo MAV, Castro WH, Garcia AG, Mesquita RA. Mucosal varicosities: case report treated with monoethanolamine oleate. *Med Oral Pathol Oral Cir Bucal.* 2006;11:E44-6.
 11. Johann ACBR, Aguiar MCF, do Carmo MAV, Gomez RS, Castro WH, Mesquita RA. Sclerotherapy of benign oral vascular lesion with ethanolamine oleate: An open clinical trial with 30 lesions. *Oral Surg Oral Med Oral Pathol Oral Rad Endo.* 2005;100:579-84.
 12. Funayama T, Kodama T, Usuda T. A case of varices of the mandibular gingiva. *Nihon Koku Geka Gakkai Zassh.* 1973;19:199-201.
 13. Lazos JP, Piemonte ED, Panico RL. Oral varix: a review. *Gerodontology.* 2015;32:82-9.
 14. Lyng Pedersen AM, Nauntofte B, Smidt D, Torpet LA. Oral mucosal lesions in older people: relation to salivary secretion, systemic diseases and medications. *Oral Dis.* 2015;21:721-9.
 15. Gordón-Núñez MA, Carvalho MV, Benevenuto TG, Lopes MF, Silva LM, Galvão HC. Oral Pyogenic Granuloma: A Retrospective Analysis of 293 Cases in a Brazilian Population. *J Oral Maxillofac Surg.* 2010;68:2185-8.

Conflicts of interest

This study was supported by National Council of Technological and Scientific Development (CNPq, # 309322/2015-4), Brazil. RA Mesquita is research funded by the CNPq. The authors report no conflicts of interest related to this case report.